1/4

FIGURE 1



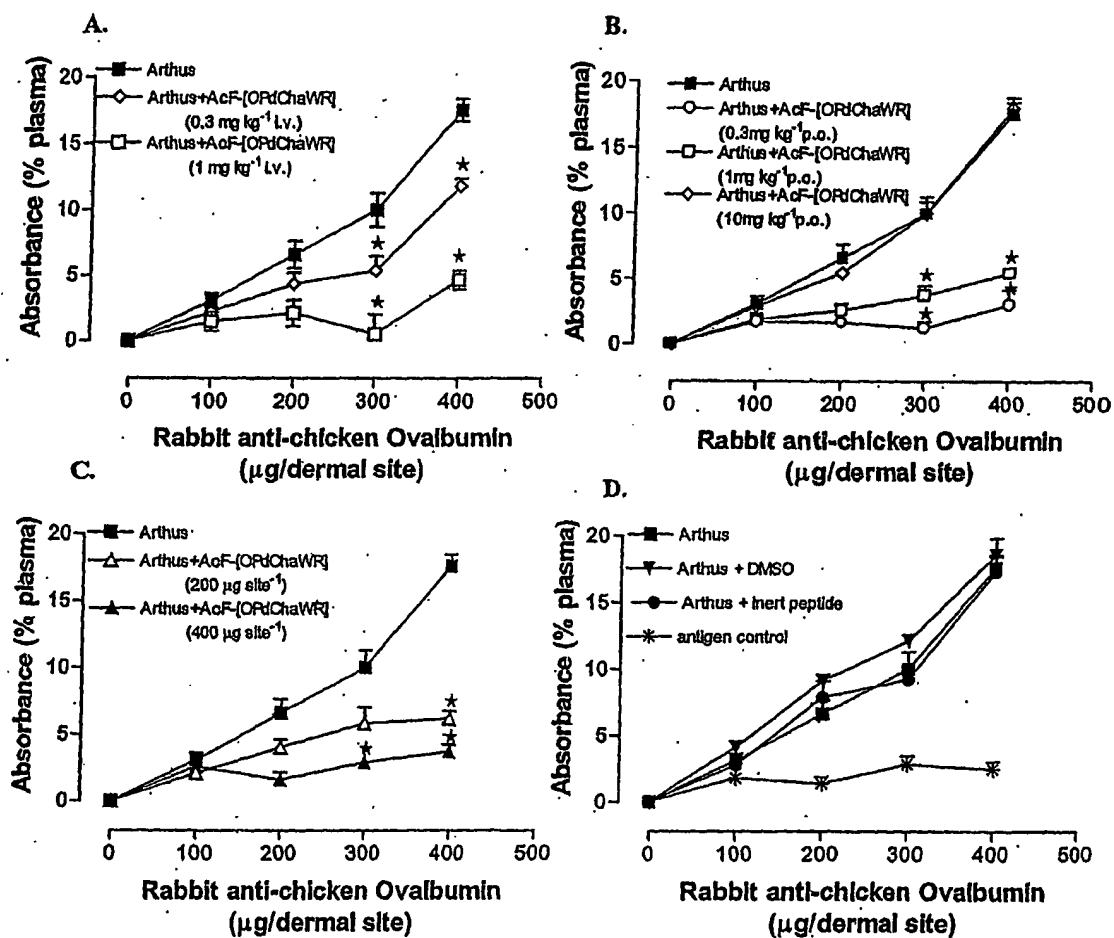

2/4

FIGURE 2

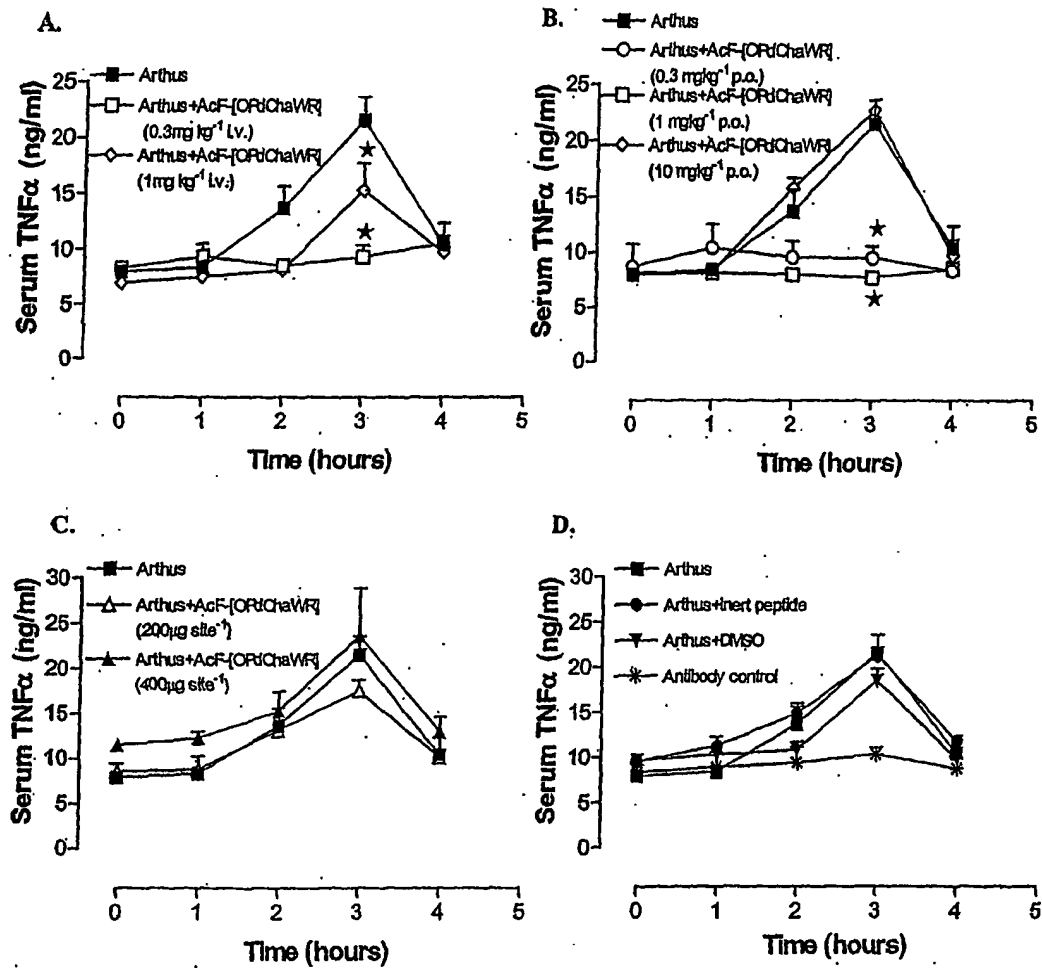

FIGURE 3

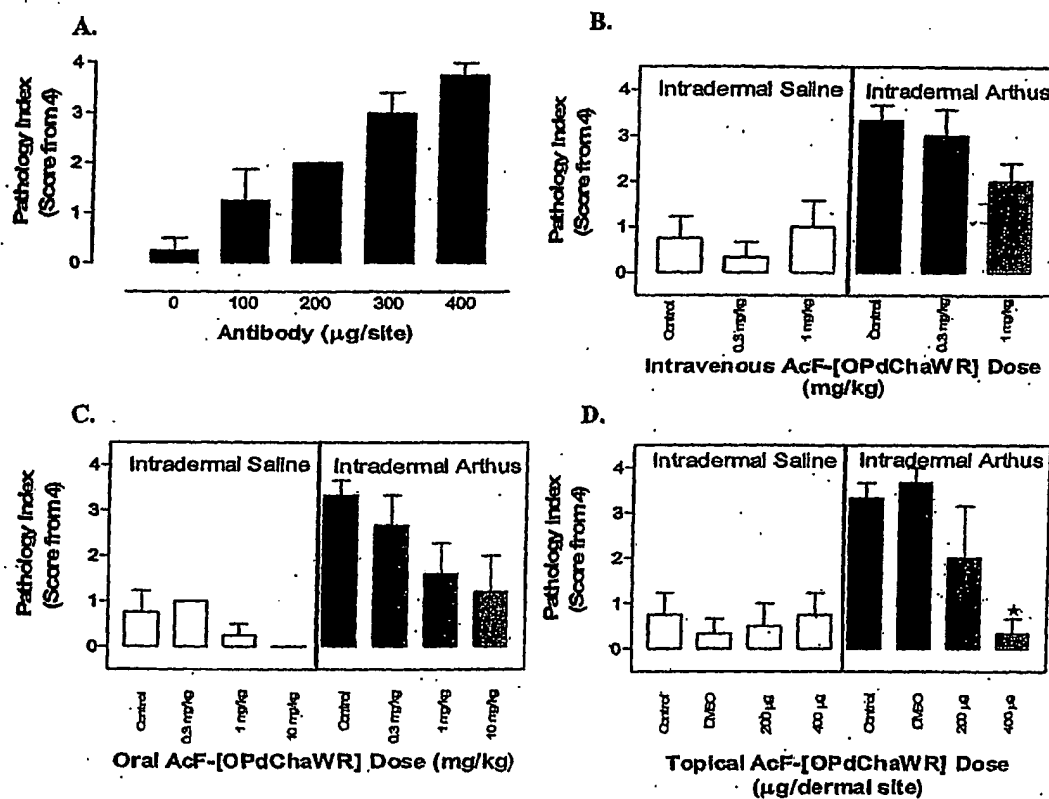

FIGURE 4

Allergic dermatitis (flens). Extensive hair loss due to chronic itching/scratching. PMOX3 treatment begins (0.3 mg/kg s.c /day)



Day 20 of treatment. Strong hair regrowth is apparent, eg note black pigmented area on top of right flank.



Day 40 of drug treatment. Hair growth is extensive and coat is almost normal.